

REVIEW ARTICLES

www.elsevier.com/locate/ymse

Rotator cuff tears with cervical radiculopathy

Steven J. Hattrup, MD^{a,*}, Robert H. Cofield, MD^b

^aDepartment of Orthopedic Surgery, Mayo Clinic Arizona, Phoenix, AZ ^bDepartment of Orthopedic Surgery, Mayo Clinic, Rochester, MN

Introduction

Shoulder pain is commonly attributed to rotator cuff tears, with an estimated 4.5 million US physician visits in 2002 for cuff problems.⁵¹ Although the tear may be treated conservatively at times, surgical repair is also a treatment option. The timing of such surgery and a reasonable estimation of the chances of success of such surgery are important considerations for the surgeon and patient. Shoulder pain can also be produced by an extrinsic cause such as cervical radiculopathy. Such a source of pain can coexist with a rotator cuff tear and have some influence on the treatment process for the cuff tear. The purpose of this review is to examine the overlap of these 2 problems and their interactions.

Anatomy

The cervical spine is composed of 7 cervical vertebrae. Whereas the first (the atlas) and second (the axis) cervical vertebrae are quite distinct in their appearance, the remaining third to seventh vertebrae are similar to each other. They articulate anteriorly via the intervertebral disks. Posteriorly, these vertebrae articulate through the facet joints, also known as zygapophyseal joints. The uncovertebral joints, or joints of Luschka, are found more laterally on the vertebral bodies and also articulate with the superior facet. The foramina for the nerve roots are formed by the facet posterolaterally and uncovertebral joints anteromedially, the pedicles, and the edge of the intervertebral disk and vertebral end plates.^{14,53} There are 8 cervical

*Reprint requests: Steven J. Hattrup, MD, Department of Orthopedic Surgery, Mayo Clinic Arizona, 5777 E Mayo Blvd, Phoenix, AZ 85054. E-mail address: hattrup.steven@mayo.edu (S.J. Hattrup). nerve roots; they exit superior to their respective vertebral body, with the exception of the eighth nerve root, which exits inferior to the seventh cervical vertebral body. The fifth through eighth cervical roots, together with the first thoracic nerve root, combine to form the trunks, divisions, and cords of the brachial plexus and, ultimately, the peripheral nerves of the upper extremity.

The rotator cuff is composed of the subscapularis, supraspinatus, infraspinatus, and teres minor muscles.¹⁸ After originating from the subscapular fossa on the scapula, the subscapularis inserts on the lesser tuberosity of the proximal humerus. The supraspinatus originates in the suprascapular fossa, the infraspinatus in the infrascapular fossa, and the teres minor from the lateral border of the scapula. These 3 muscles all insert on the greater tuberosity.

The nerve supply to the rotator cuff muscles includes the upper and lower subscapular nerves, which innervate the subscapularis muscle. The suprascapular nerve passes under the suprascapular ligament into the suprascapular fossa to innervate the supraspinatus muscle and then around the spinoglenoid notch to supply the infraspinatus muscle. The teres minor is supplied by the axillary nerve. These nerves receive fibers from the C5 and C6 spinal roots (Figure 1).

The rotator cuff muscles assist in shoulder movement. The subscapularis is an internal rotator of the glenohumeral joint, the supraspinatus is an abductor, and the infraspinatus and teres minor are external rotators. In addition, the rotator cuff muscles act in concert to stabilize the glenohumeral joint and provide an effective center of rotation for the deltoid and other shoulder girdle muscles.^{9,10}

Rotator cuff tears

The prevalence of rotator cuff tears increases with the age of the examined population.^{47,60,61,65,67} Tempelhof et al,⁶¹

1058-2746/\$ - see front matter @ 2010 Journal of Shoulder and Elbow Surgery Board of Trustees. doi:10.1016/j.jse.2010.05.007

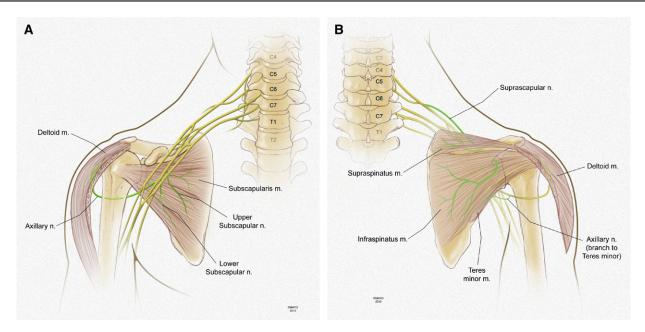

Figure 1 Anterior (A) and posterior (B) views of shoulder muscles and their nerve supply. The deltoid and teres minor muscles are innervated by the axillary nerve, a branch of the posterior cord of the brachial plexus. The subscapularis is supplied by the upper and lower subscapular nerves. The supraspinatus and infraspinatus muscles are innervated by the suprascapular nerve, which is a branch of the upper trunk of the brachial plexus. These nerves all contain fibers from the fifth and sixth cervical nerve roots.

in a study of asymptomatic volunteers, reported the frequency of a tear at 13% in the sixth decade of life, 20% in the seventh decade, 31% in the eighth decade, and finally, 51% in the ninth decade. Moosmayer et al⁴⁷ similarly examined the age-related frequency of full-thickness rotator cuff tears in asymptomatic volunteers. The overall prevalence was 7.6%, increasing from 2.1% at age 50 to 59 years, to 5.7% at 60 to 69 years, and to 15% at 70 to 79 years. Worland et al⁶⁵ reported a much higher prevalence of full-thickness tearing, at 40%, over the age of 50 years.

The presentation of a rotator cuff tear can be quite variable. Some patients are asymptomatic with preserved function and little if any pain.^{42,51,56} At the other extreme, patients may have severe pain with use, sleep disturbance, and profound dysfunction. Irrespective of symptoms, the presence of a rotator cuff tear has been associated with both muscle atrophy and fatty infiltration.^{28,48} These factors have been shown by Gerber et al²³ to be inversely related to loss of strength in the shoulder. Successful repair of the cuff tear has been shown only to retard the advancement of fatty infiltration and modestly improve the degree of muscle atrophy.^{23,24} Conversely, both conservative management of the tear and failure of the surgical repair lead to increased atrophy and degeneration.^{23,69} Although patients tend to have superior outcomes if the repair heals, patients are still often clinically improved with unsuccessful rotator cuff repair.31,35 Nevertheless, fatty infiltration of the supraspinatus and infraspinatus, atrophy of the supraspinatus, and glenohumeral osteoarthritis all worsen after a failed repair.^{24,35} Increased atrophy and fatty infiltration are in

turn related to estimates of residual muscle function based on motor unit amplitude on electromyograms (EMGs).⁴⁹

The increased prevalence of tears over time, the common finding of an increase in tear size, and the worsening of the muscle functional capacity with progressive atrophy and fatty infiltration have led some surgeons to believe that rotator cuff tears should be repaired early in their course.^{24,66} Ellman et al²² showed poorer results with surgery with increased preoperative weakness of the shoulder, less active range of motion, and narrowing of the acromiohumeral distance suggestive of a larger tear. Burkhart et al,¹¹ while finding that patients with advanced fatty infiltration of the cuff muscles can often benefit from rotator cuff repair, also found that the improvement was not nearly as good in the patients with more advanced fatty infiltration. Other authors have believed that the symptoms from rotator cuff tears, especially from chronic tears, can often be successfully treated with nonoperative measures.^{42,43,51,56,69} As noted previously, progressive deterioration of the torn musculotendinous unit will continue.

Cervical radicular disease

Similar to rotator cuff disease, degenerative disk disease is age related.⁴⁴ Beginning in the third decade of life, the hydration of the nucleus starts to diminish, accompanied by fissuring of the annulus.^{1,42,50} Subtle instability of the disk–vertebral body complex can result, followed by development of osteophytes in the facet joints and joints of

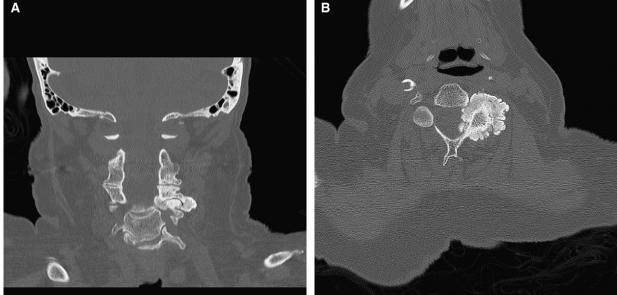

Figure 2 Anteroposterior (A) and lateral (B) computed tomography images of this cervical spine show unusually prolific hypertrophic arthrosis of the facet joint producing severe narrowing of the left C4-5 foramina consistent with a C5 radiculopathy.

Luschka and, ultimately, narrowing of the spinal foramina. The sum of these age-related degenerative changes in the spinal column is termed "spondylosis."⁵⁵ It is extremely common, evidenced in approximately 80% to 85% of individuals as they approach the mid-sixth to seventh decade of life.^{37,39,44} Degenerative disk disease is most commonly found at the C5-6 interspace.³⁹

Spondylosis can result in axial neck pain, as well as cervical radiculopathy and cervical myelopathy.55 "Radiculopathy" refers to the presence of pain, sensory changes, or motor deficits in a dermatomal distribution and can exist with or without neck pain. Myelopathy is diagnosed when long track signs in the upper and lower extremities are present. Radiculopathy is generally produced by 1 of 2 mechanisms.^{1,50} Most commonly, disk herniation occurs through an annular fissure, typically through the posterior lateral disk.⁵⁰ Alternatively, foraminal stenosis due to the degenerative changes can impinge on the nerve root (Figure 2). Other potential etiologies of compressive radiculopathy include trauma, synovial cyst, tumor, meningeal cyst, and arteriovenous fistula.¹

The clinical presentation of cervical radiculopathy was examined by Henderson et al.³³ After analyzing over 700 patients, they found that arm pain was present in 99%, sensory changes in 85%, and neck pain in 80%. In addition, reflex changes were present in 71% and motor deficits in 68%. The localization of the arm pain is related to the level of root compression. A C4 radiculopathy can produce pain radiating from the neck to the superior aspect of the shoulder and posteriorly to the scapula.¹ Motor findings can be difficult to detect with this level of a lesion. Rotator cuff disease is more commonly mimicked by a C5 radiculopathy. Pain in this situation is commonly localized to the shoulder and weakness found in abduction and external rotation of the shoulder.¹⁴ Weakness from cervical radiculopathy is usually incomplete; profound weakness and atrophy are uncommon except in chronic neglected cases.⁴⁵ This pattern of pain and weakness can also be produced by a suprascapular neuropathy.^{21,57}

The diagnosis of a radiculopathy can be made with welldefined symptoms and neurologic examination with a corresponding structural lesion on an imaging study, generally a magnetic resonance imaging study.^{1,6} Electrophysiologic studies can be useful to confirm the diagnosis and to exclude other neurologic conditions.^{14,45,46,55} In a radiculopathy, fibrillation potentials and positive sharp waves will typically be present in the paraspinal muscles and the muscles of the involved myotome. Alrawi et al³ showed that the use of neurophysiologic testing led to superior results when the clinical and imaging examinations were inconclusive. Nerve conduction and electromyographic studies can also be useful to detect the presence of coexisting nerve entrapment such as carpal tunnel syndrome. Described by Upton and McComas,⁶² this "double-crush" phenomenon results from increased sensitivity of a nerve to compression injury distal to a more proximal condition.

Although the presence of spondylosis becomes progressively more common through life, the peak incidence and prevalence of cervical radiculopathy are both in the sixth decade of life and then decline.^{54,59} Researchers at the Mayo Clinic found the annual incidence of radiculopathy to be 83 per 100,000 population in a study of Olmsted County, Minnesota.⁵⁴ The most common level of radiculopathy was found to be at the C7 root, followed by

the C6 nerve root. A group of researchers carried out a door-to-door survey in a Sicilian municipality, with a population of 7,653, and found a prevalence of cervical radiculopathy of 3.5 per 1,000 individuals.⁵⁹

Natural history of cervical radiculopathy

Cervical radiculopathy is commonly treated nonoperatively, at least initially, with measures such as analgesics, anti-inflammatory medication, muscle relaxants, corticosteroids, injections, and physical modalities including traction.^{12,15,17,34,52,55,64} At long-term follow-up of 10 to 25 years, Gore et al²⁷ reported that nonoperative management was associated with complete symptom resolution in 43% of patients, partial resolution in 25%, and continued moderate to severe pain in the remaining 32%. In another long-term study, by Lees and Turner,³⁸ of 51 patients followed up for 2 to 19 years, 43% of the patients had only a single episode of radicular pain, 29% had mild symptoms, and the remaining 27% had more substantial symptoms.

Surgical treatment for cervical radiculopathy is typically indicated for persistent, disabling radicular pain, progressive motor deficit, or disabling motor loss.^{55,58} In the epidemiologic study of the Mayo Clinic, 26% of patients underwent surgery within 3 months of the diagnosis.⁵⁴ Rapid improvement of symptoms is typical, and prolonged relief of symptoms can be expected in approximately 70% to 90% of patients after either anterior or posterior surgery. 4,7,15,25,26,33,40 Henderson et al³³ described 91% excellent and good results with posterior-lateral foraminotomy in 846 cases. Relief of arm pain and paresthesia were achieved in 96% of patients and resolution of the motor deficit in 98%. Arnasson et al⁴ found that axial neck pain persisted in roughly one-half of patients irrespective of conservative or surgical treatment, but radicular symptoms responded substantially better to surgery, with over 70% of patients having improved. After anterior surgery, Lundsford et al⁴⁰ found that 77% of patients had complete relief of symptoms initially, yet 38% had recurrent symptoms at some time during the 1 to 7 years of follow-up. At a mean follow-up of 6 years after anterior diskectomy and fusion, Bohlman et al.⁷ found that all patients had improvement or resolution of their preoperative motor deficit. Of 55 patients, 53 had complete resolution. Sensory deficits resolved in 71 of 77 patients. Only 6 of the 122 total patients had persistent radicular pain to any degree, but neck pain was present in 37.

The study in Olmsted County, Minnesota, found that the C5 nerve root was involved in a monoradiculopathy in 6.6% of cases and combined in a C5-6 radiculopathy in another 10.3% of patients.⁵⁴ In an earlier study, Yoss et al,⁶⁸ examining radiculopathy from cervical disk protrusion, reported that the C5 nerve root was involved in only 2% of their cases. Chang et al¹⁶ reviewed the results of surgical treatment of 14 patients presenting with deltoid weakness from a C5 radiculopathy. Responsible lesions were found at

the C3-4, C4-5, and C5-6 levels. Improvement was consistently noted, with muscle strength improving from a mean grade of 2.57 to 4.14 and the mean score for radicular pain on a visual analog pain scale decreasing from 7.64 to 3.21.

Rotator cuff tearing and nerve injury

Given the high prevalence of rotator cuff tears, it should not be surprising that tears may coexist with nerve injuries as well. Suprascapular neuropathy, especially in the patient with larger cuff tears, is well recognized.^{2,5,41} This neuropathy may be related to increased tension on the suprascapular neuropathy after cuff repair is common.¹⁹ Rotator cuff tearing has also been described with brachial plexopathy, particularly in patients with a shoulder dislocation leading to cuff tearing and a plexopathy.^{29,30,36} Other possibilities include more distal compression neuropathies such as carpal tunnel syndrome and, of course, cervical radiculopathy. It is important to be aware of these possibilities to formulate an appropriate treatment plan.

Information in the literature regarding the incidence of musculoskeletal shoulder disorders in combination with neurologic conditions is otherwise relatively limited. Vad and a group from the Hospital for Special Surgery examined 25 patients with full-thickness rotator cuff tears and significant shoulder muscle atrophy with electromyog-raphy.⁶³ In this select group, 28% of patients also had a neurologic condition. Four patients had an upper trunk or axillary neuropathy, two had a suprascapular neuropathy, and the final patient had a C6 cervical radiculopathy. These authors point out that the need to properly and preoperatively diagnose any nerve lesion as a neuropathy may well lead to a slower recovery and poorer outcome.

Date and Gray²⁰ examined 33 patients with a total of 38 upper extremity EMGs. All patients had been initially diagnosed with shoulder impingement syndrome. No instances of suprascapular neuropathy were found. In this study, 2 patients (5.3%) were believed to have a C5/6 radiculopathy, and 9 more patients (23.7%) were considered to have a possible radiculopathy. The neurologic examination was normal in 7 of these 11 cases. In their examination of suprascapular neuropathy in conjunction with massive rotator cuff tearing, Costouros et al¹⁹ reported 14 positive EMGs out of the 26 massive tears. Seven of these showed suprascapular neuropathy; four, axillary neuropathy; two, brachial plexopathy; and one, cervical radiculopathy.

Cannon et al¹³ reviewed the incidence of 4 specific musculoskeletal disorders (myofascial pain, impingement syndrome, lateral epicondylitis, and de Quervain tenosynovitis) in patients referred for electrodiagnostic testing for suspected cervical radiculopathy. Musculoskeletal diagnoses were based on physical examination, and imaging studies for rotator cuff tearing were not performed. Given these limitations, they found an incidence of musculoskeletal disorders of 29% in those patients with a documented cervical radiculopathy.

Although the information in the literature on the prevalence of a combined disorder of rotator cuff tearing and cervical radiculopathy is limited, any discussion of treatment is even more so. Hawkins et al³² did investigate this complex problem of neck and shoulder disorders in 13 patients who underwent a combined 26 shoulder procedures and anterior cervical fusions. This study has significant limitations. Only 3 of the 13 patients had a rotator cuff tear; the remainder had impingement syndrome treated with subacromial decompression. All patients had an anterior cervical fusion, but electromyography results for documentation of actual cervical radiculopathy were not provided. Given these study limitations, 9 of the 13 patients (69%) had excellent to good results overall at last follow-up.

Brown et al⁸ reviewed their results for rotator cuff repair in patients with coexisting infraclavicular nerve injuries. They identified 15 patients, 13 of whom had surgical repair. The nerve injuries found on electromyography were 12 axillary lesions, 4 suprascapular lesions, and a single musculocutaneous lesion. Eight patients had complete and seven had incomplete nerve recovery. Satisfactory pain relief was achieved in 87% of patients, with good to excellent function in 60%. The authors concluded that patients responded well to rotator cuff repair with expectant management of the nerve lesion, yet the results were inferior to those of isolated rotator cuff repair. Favorable results in other cases of rotator cuff repair with acute brachial plexopathy have also been separately reported by several authors.^{29,30,36} Güven et al³⁰ recommended early repair of the cuff tear because of the good prognosis for the plexus lesion. A case reported by Kay et al,³⁶ however, still had limited elevation of 140° at 1 year of follow-up, with grade 4+/5 strength, suggesting lesser results than with an isolated repair.

Recommendations for treatment

It is clear that any recommendations for the treatment of an individual with a rotator cuff tear and concomitant cervical radiculopathy are based on expert opinion or level V evidence. There are no randomized or cohort studies currently present in the literature. The single retrospective case series study regarding the management of the patient with cervical spine and shoulder problems published by Hawkins et al³² is severely limited in its value by the small number of included patients with rotator cuff tearing and with radiculopathy. The surgeon at this time is therefore left with making an educated decision after review of related information in the literature.

This literature informs us that rotator cuff tears are more prevalent with increasing age of the patient and many of the tears become larger over time. Rotator cuff tears are associated with progressive atrophy and fatty infiltration of the cuff muscles, and these changes are only stabilized by successful repair of the tendons but not reversed. Furthermore, anatomic healing of repaired tendons becomes less common with increasing size of the tear. Thus repair is often considered appropriate to recommend to patients for reasons beyond symptom relief.

Whereas cervical spondylosis is similarly age related, cervical radiculopathy is most prevalent in the sixth decade of life. Similar to rotator cuff tearing, cervical radiculopathy can produce shoulder pain, weakness, and muscle atrophy. Severe pain or muscle weakness will lead many patients to undergo surgical decompression with or without fusion. Pain relief with restoration of strength is typically rapid, although many patients will have some recurrence of symptoms later in life.

The approach to the management of the patient with both rotator cuff tearing and cervical radiculopathy must begin with the appropriate diagnosis. Recognition of the dual nature of the source of the patient's disability will aid in the establishment of a treatment plan and the recognition that more than 1 procedure may be necessary for a satisfactory outcome. Although an EMG is not routinely indicated in patients with rotator cuff disease, those patients with more advanced degrees of atrophy for the size of their tear are at a relatively high risk for a coexisting neuropathy and an EMG should be considered as part of their workup. Additional signs and symptoms that should raise the clinicians' index of suspicion for a radiculopathy and consideration of an EMG include an unusual intensity of the shoulder pain, abrupt and atraumatic onset of symptoms, non-mechanical features, dermatomal sensory changes, and associated muscle weakness (eg, biceps weakness). Further imaging studies such as cervical spine magnetic resonance imaging are chosen based on the results of the EMG.

Repair may be considered for most active patients with a full-thickness rotator cuff tear; conversely, most patients will be successfully treated nonoperatively for a cervical radiculopathy. Because surgery for radiculopathy is carried out for neurologic compromise or for unremitting pain, this procedure would generally take priority over the rotator cuff repair. After satisfactory resolution of this situation, then the decision on proceeding with cuff repair should take place. There is no information in the literature to suggest whether these patients can anticipate as satisfactory an outcome from their cuff repair as the patients without neurologic lesions. However, the work by Chang et al¹⁶ on the results of treatment for C5 radiculopathy indicated that some residual weakness may persist. Muscle strength in their patients improved only from a mean grade of 2.57 to 4.14. Patients were improved but not to normal strength on average. The recovery of patients from rotator cuff surgery with cervical radiculopathy, particularly a C5 radiculopathy, may well be similar to the lesser results achieved from cuff repair in patients with brachial plexus. Nevertheless, it remains that this question has not been addressed and answered in the literature.

Conclusion

Although an examination of the independent prevalence rates of rotator cuff tearing and cervical radiculopathy indicates that these are both common problems, the information in the literature on coexisting lesions is sparse and describes only occasional cases. The diagnosis of the presence of both lesions is important for proper treatment planning and guidance of the patient. If surgical treatment of the radiculopathy is indicated, this surgery should take priority, followed by rotator cuff repair after recovery from the cervical surgery. Outcomes from rotator cuff repair in this setting may well be inferior to the results of isolated cuff repair, but this has not yet been documented in published studies.

Disclaimer

The authors, their immediate families, and any research foundations with which they are affiliated have not received any financial payments or other benefits from any commercial entity related to the subject of this article and have no potential conflicts of interest related to this manuscript.

References

- Abbed KM, Coumans J-VCE. Cervical radiculopathy: pathophysiology, presentation, and clinical evaluation. Neurosurgery 2007; 60(Suppl 1):S28-34. doi:10.1227/01.NEU.0000249223.51871.C2
- Albritton MJ, Graham RD, Richards RS II, Basamania CJ. An anatomic study of the effects on the suprascapular nerve due to retraction of the supraspinatus muscle after a rotator cuff tear. J Shoulder Elbow Surg 2003;12:497-500. doi:10.1016/S1058-2746(03)00182-4
- Alrawi MF, Khalil NM, Mitchell P, Hughes SP. The value of neurophysiological and imaging studies in predicting outcome in the surgical treatment of cervical radiculopathy. Eur Spine J 2007;16: 495-500. doi:10.1007/s00586-006-0189-6
- Arnasson O, Carlsson CA, Pellettieri L. Surgical and conservative treatment of cervical spondylotic radiculopathy and myelopathy. Acta Neurochir 1987;84:48-53. doi:10.1007/BF01456351
- Asami A, Sonohata M, Morisawa K. Bilateral suprascapular nerve entrapment syndrome associated with rotator cuff tear. J Shoulder Elbow Surg 2000;9:70-2. doi:10.1016/S1058-2746(00)90013-2
- Ashkan K, Johnston P, Moore AJ. A comparison of magnetic resonance imaging and neurophysiological studies in the assessment of cervical radiculopathy. Br J Neurosurg 2002;16:146-8. doi:10.1080/ 02688690220131741
- Bohlman HH, Emery SE, Goodfellow DB, Jones PK. Robinson anterior cervical discectomy and arthrodesis for cervical radiculopathy: long-term follow-up of one hundred and twenty-two patients. J Bone Joint Surg Am 1993;75:1298-307.
- Brown TD, Newton PM, Steinmann SP, Levine WN, Bigliani LU. Rotator cuff tears and associated nerve injuries. Orthopedics 2000;23:329-32.
- Burkhart SS. Arthroscopic repair of massive rotator cuff tears. Clin Orthop Relat Res 2001:107-18.

- Burkhart SS. Reconciling the paradox of rotator cuff repair versus debridement: a unified biomechanical rationale for the treatment of massive rotator cuff tears. Arthroscopy 1994;10:4-19. doi:10.1016/ S0749-8063(05)80288-9
- Burkhart SS, Barth JRH, Richards DP, Zlatkin MB, Larsen M. Arthroscopic repair of massive rotator cuff tears with stage 3 and 4 fatty degeneration. Arthroscopy 2007;23:347-54. doi:10.1016/j.arthro. 2006.12.012
- Bush K, Hillier S. Outcome of cervical radiculopathy treated with periradicular/epidural corticosteroid injections: a prospective study with independent clinical review. Eur Spine J 1996;5:319-25. doi:10. 1007/BF00304347
- Cannon DE, Dillingham TR, Miao H, Andary MT, Pezzin LE. Musculoskeletal disorders in referrals for suspected cervical radiculopathy. Arch Phys Med Rehabil 2007;88:1256-9. doi:10.1016/j.apmr. 2007.07.010
- Carette S, Fehlings MG. Cervical radiculopathy. N Engl J Med 2005; 353:392-9. doi:10.1056/NEJMcp043887
- Carragee EJ, Hurwitz EL, Cheng I, Carroll LJ, Nordin M, Guzman J, et al. Treatment of neck pain. Injections and surgical interventions: results of the Bone and Joint Decade 2000-2010 task force on neck pain and its associated disorders. Spine 2008;33(Suppl):S153-69. doi: 10.1097/BRS.0b013e31816445ea
- Chang H, Park J-B, Hwang J-Y, Song K-J. Clinical analysis of cervical radiculopathy causing deltoid paralysis. Eur Spine J 2003;12:517-21. doi:10.1007/s00586-003-0541-z
- Cicala RS, Thoni K, Angel JJ. Long-term results of cervical epidural steroid injections. Clin J Pain 1989;5:143-5.
- Clark JM, Harryman DT II. Tendons, ligaments, and capsule of the rotator cuff: gross and microscopic anatomy. J Bone Joint Surg Am 1992;74:713-25.
- Costouros JG, Porramatikul M, Lie DT, Warner JP. Reversal of suprascapular neuropathy following arthroscopic repair of massive supraspinatus and infraspinatus rotator cuff tears. Arthroscopy 2007; 23:1152-61. doi:10.1016/j.arthro.2007.06.014
- Date ES, Gray LA. Electrodiagnostic evidence for cervical radiculopathy and suprascapular neuropathy in shoulder pain. Electromyogr Clin Neurophysiol 1996;36:333-9.
- Drez D Jr. Suprascapular neuropathy in the differential diagnosis of rotator cuff injuries. Am J Sports Med 1976;4:43-5.
- Ellman H, Hanker G, Bayer M. Repair of the rotator cuff. End-result study of factors influencing reconstruction. J Bone Joint Surg Am 1986;68:1136-44.
- Gerber C, Schneeberger AG, Hoppeler H, Meyer DC. Correlation of atrophy and fatty infiltration on strength and integrity of rotator cuff repairs: a study in thirteen patients. J Shoulder Elbow Surg 2007;16: 691-6. doi:10.1016/j.jse.2007.02.122
- Gladstone JN, Bishop JY, Lo IKY, Flatow EL. Fatty infiltration and atrophy of the rotator cuff do not improve after rotator cuff repair and correlate with poor functional outcome. Am J Sports Med 2007;35: 719-28. doi:10.1177/0363546506297539
- Goldberg EJ, Singh K, Van U, Garretson R, An HS. Comparing outcomes of anterior cervical discectomy and fusion in workman's versus nonworkman's compensation population. Spine J 2002;2:408-14. doi:10. 1016/S1529-9430(02)00441-2
- Gore DR, Sepic SB. Anterior cervical fusion for degenerated or protruded discs. A review of one hundred forty-six patients. Spine 1984;9:667-71.
- Gore DR, Sepic SB, Gardner GM, Murray MP. Neck pain: a long-term follow-up of 205 patients. Spine 1987;12:1-5.
- Goutallier D, Postel JM, Bernageau J, Lavau L, Voisin MC. Fatty muscle degeneration in cuff ruptures. Pre- and postoperative evaluation by CT scan. Clin Orthop Relat Res 1994:78-83.
- Groh GI, Rockwood CA Jr. The terrible triad; anterior dislocation of the shoulder associated with rupture of the rotator cuff and injury to the brachial plexus. J Shoulder Elbow Surg 1995;4:51-3.

- Güven O, Akbar Z, Yalcin S. Gündeş H. Concomitant rotator cuff tear and brachial plexus injury in association with anterior shoulder dislocation: unhappy triad of the shoulder. J Orthop Trauma 1994;5: 429-30.
- Harryman GT II, Mack LA, Wang KY, Jackins SE, Richardson ML, Matsen FA III. Repairs of the rotator cuff. Correlation of functional results with integrity of the cuff. J Bone Joint Surg Am 1991;73: 982-9.
- Hawkins RJ, Bilco T, Bonutti P. Cervical spine and shoulder pain. Clin Orthop Relat Res 1990:142-6.
- Henderson CM, Hennessy RG, Shuey HM Jr, Shackelford EG. Posterior-lateral foraminotomy as an exclusive operative technique for cervical radiculopathy: a review of 846 consecutively operated cases. Neurosurgery 1983;13:504-12.
- 34. Joghateaei T, Massoud A, Khaksar H. The effect of cervical traction combined with conventional therapy on grip strength on patients with cervical radiculopathy. Clin Rehabil 2004;18:879-87. doi:10.1191/ 0269215504cr828oa
- Jost B, Pfirrmann CWA, Gerber C. Clinical outcome after structural failure of rotator cuff repairs. J Bone Joint Surg Am 2000;82:304-14.
- Kay SP, Yaszemski MJ, Rockwood CA Jr. Acute tear of the rotator cuff masked by simultaneous palsy of the brachial plexus. J Bone Joint Surg Am 1988;70:611-2.
- Kellgren J, Lawrence J. Osteoarthrosis and disc degeneration in an urban population. Ann Rheum Dis 1958;17:388-97.
- Lees F, Turner JW. Natural history and prognosis of cervical spondylosis. Br Med J 1963;2:1607-10.
- Lehto IJ, Tertti MO, Komu ME, Paajanen HE, Tuominen J, Kormano MJ. Age-related MRI changes at 0.1 T in cervical discs in asymptomatic subjects. Neuroradiology 1994;36:49-53.
- Lundsford LD, Bissonette DJ, Jannettta PJ, Sheptak PE, Zorub DS. Anterior surgery for cervical disease. Part 1: treatment of lateral cervical herniation in 253 cases. J Neurosurg 1980;53:1-11. doi:10. 3171/jns.1980.53.1.0001
- Mallon WJ, Wilson RJ, Basamania CJ. The association of suprascapular neuropathy with massive rotator cuff tears: a preliminary report. J Shoulder Elbow Surg 2006;15:395-8. doi:10.1016/j.jse.2005. 10.019
- Marx RG, Koulouvaris P, Chu SK, Levy BA. Indications for surgery in clinical outcome studies of rotator cuff repair. Clin Orthop Relat Res 2009;467:450-6. doi:10.1007/s11999-008-0585-9
- Matsen FA III. Rotator cuff failure. N Engl J Med 2008;358:2138-47. doi:10.1056/NEJMcp0800814
- 44. Matsumoto M, Fujimura Y, Suzuki N, Nishi Y, Nakamura M, Yabe Y, et al. MRI of cervical intervertebral discs in asymptomatic subjects. J Bone Joint Surg Br 1998;80:19-24.
- McGillicuddy JE. Cervical radiculopathy, entrapment neuropathy, and thoracic outlet syndrome: how to differentiate? J Neurosurg Spine 2004;1:179-87. doi:10.3171/spi.2004.1.2.0179
- Misamore GW, Lehman DE. Parsonage-Turner syndrome (acute brachial neuritis). J Bone Joint Surg Am 1996;78:1045-8.
- Moosmayer S, Smith HJ, Tariq R, Larmo A. Prevalence and characteristics of asymptomatic tears of the rotator cuff. An ultrasonographic and clinical study. J Bone Joint Surg Br 2009;91:196-200. doi:10. 1302/0301-620X.91B2
- Nakagaki K, Ozaki J, Tomita Y, Tamai S. Fatty degeneration in the supraspinatus muscle after rotator cuff tear. J Shoulder Elbow Surg 1996;5:194-200.
- Nakagaki K, Ozaki J, Tomita Y, Tamai S. Function of supraspinatus muscle with torn cuff evaluated by magnetic resonance imaging. Clin Orthop Relat Res 1995:144-51.

- Nasca RJ. Cervical radiculopathy: current diagnostic and treatment options. J Surg Orthop Advances 2009;18:13-8.
- Oh LS, Woll BR, Hall MP, Levy BA, Marx RG. Indications for rotator cuff repair: a systematic review. Clin Orthop Relat Res 2007;455:52-63. doi:10.1097/BLO.0b013e31802fc175
- Olivero WC, Dulebohn SC. Results of halter cervical traction for the treatment of cervical radiculopathy: retrospective review of 81 patients. Neurosurg Focus 2002;12:1-4. doi:10.3171/foc.2002.12.2.4
- Polston DW. Cervical radiculopathy. Neurol Clin 2007;25:373-85. doi: 10.1016/j.ncl.2007.01.012
- Radhakrishnan K, Litchy WJ, O'Fallon WM, Kurland LT. Epidemiology of cervical radiculopathy: a population-based study from Rochester, Minnesota, 1976 through 1990. Brain 1994;117:325-5.
- Rao RD, Currier BL, Albert TJ, Bono CM, Marawar SV, Poelstra KA, et al. Degenerative cervical spondylosis: clinical syndromes, pathogenesis, and management. Instr Course Lect 2008;57:447-69.
- Rees JL. The pathogenesis and surgical treatment of tears of the rotator cuff. J Bone Joint Surg Br 2008;90:827-32. doi:10.1302/0301-620X.90B7
- Rengachary SS, Neff JP, Singer PA, Brackett CE. Suprascapular entrapment neuropathy: a clinical, anatomical, and comparative study. Part 1: clinical study. Neurosurgery 1979;5:441-5.
- Rhee JM, Yoon T, Riew KD. Cervical radiculopathy. J Am Acad Orthop Surg 2007;15:486-94.
- Salemi G, Savettieri G, Meneghini F, Di Benedetto ME, Ragonese P, Morgante L, et al. Prevalence of cervical spondylotic radiculopathy: a door-to-door survey in a Sicilian municipality. Acta Neurol Scand 1996;93:184-8.
- Sher JS, Uribe JW, Posada A, Murphy BJ, Zlatkin MB. Abnormal findings on magnetic resonance images of asymptomatic shoulders. J Bone Joint Surg Am 1995;77:10-5.
- Tempelhof S, Rupp S, Seil R. Age-related prevalence of rotator cuff tears in asymptomatic shoulders. J Shoulder Elbow Surg 1999;8:296-9.
- Upton AR, McComas AJ. The double crush in nerve entrapment syndromes. Lancet 1973;2:359-62.
- Vad VB, Southern D, Warren RF, Altchek DW, Dines D. Prevalence of peripheral neurologic injuries in rotator cuff tears with atrophy. J Shoulder Elbow Surg 2003;12:333-6. doi:10.1016/S1058-2746(03) 00040-5
- Vallée J-N, Feydy A, Carlier RY, Mutschler C, Mompoint D, Vallée CA. Chronic cervical radiculopathy: lateral approach periradicular corticosteroid injection. Radiology 2001;218:886-92.
- Worland RL, Lee D, Orozco CG, SozaRex F, Keenan J. Correlation of age, acromial morphology, and rotator cuff tear pathology diagnosed by ultrasound in asymptomatic patients. J South Orthop Assoc 2003; 12:23-6.
- Yadav H, Nho S, Romeo A, MacGillivray JD. Rotator cuff tears: pathology and repair. Knee Surg Sports Traumatol Arthrosc 2009;17: 409-21. doi:10.1007/s00167-008-0686-8
- Yamaguchi K, Ditsios K, Middleton WD, Hildebolt CF, Galatz LM, Teefey SA. The demographic and morphological features of rotator cuff disease: a comparison of asymptomatic and symptomatic shoulders. J Bone Joint Surg Am 2006;88:1699-704. doi:10.2106/JBJS.E. 00835
- Yoss RE, Corbin KB, MacCarty CS, Love JG. Significance of symptoms and signs in localization of involved root in cervical disc protrusion. Neurology 1957;7:673-83.
- Zingg PO, Jost B, Sukthankar A, Buhler M, Pfirrmann CW, Gerber C. Clinical and structural outcomes of nonoperative management of massive rotator cuff tears. J Bone Joint Surg Am 2007;89:1928-34. doi:10.2106/JBJS.F.01073